

## Upper Right Cuspid - Congenitally Missing Tooth #6



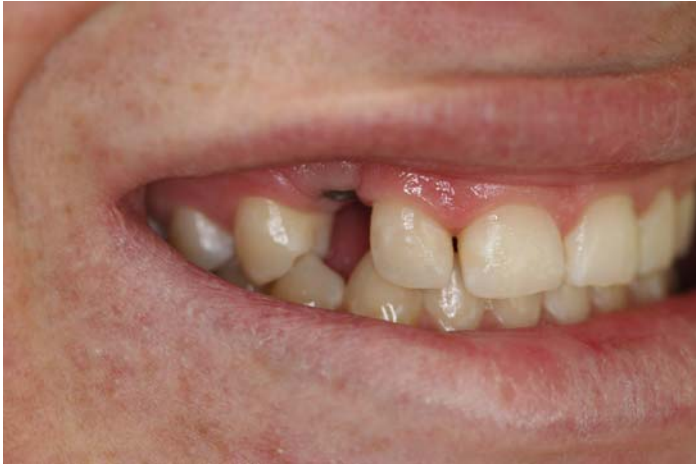

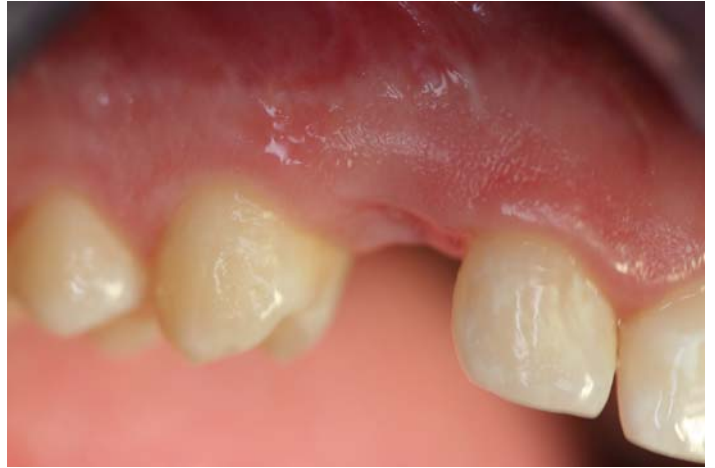

View of congenitally missing tooth #6



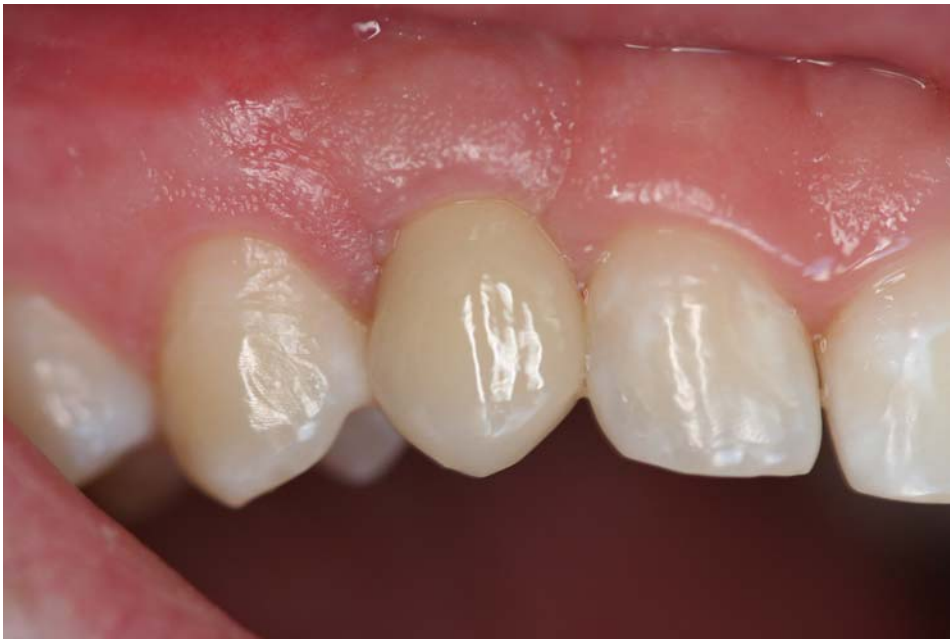

Final restoration: Porcelain Fused to Gold crown



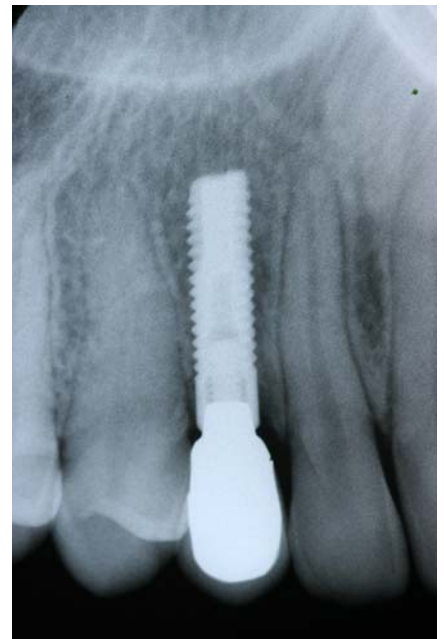

Implant-Abutment-Crown