

Non-Restorable Lower Teeth. Restored with Two Ball Attachments



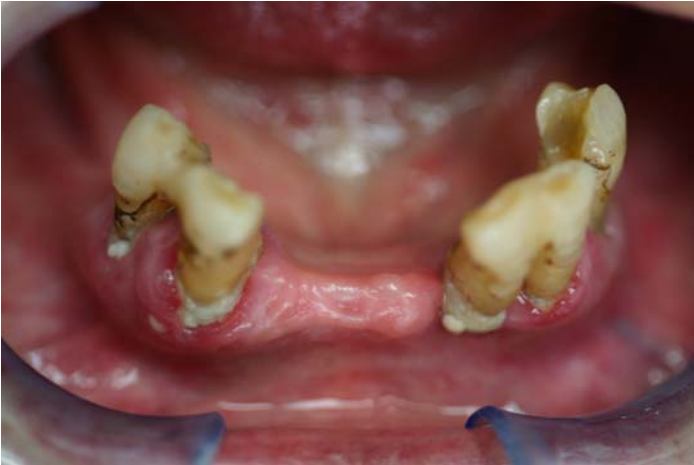

Pre-op: Periodontal hopeless #21, 22, 23, 27 & 28



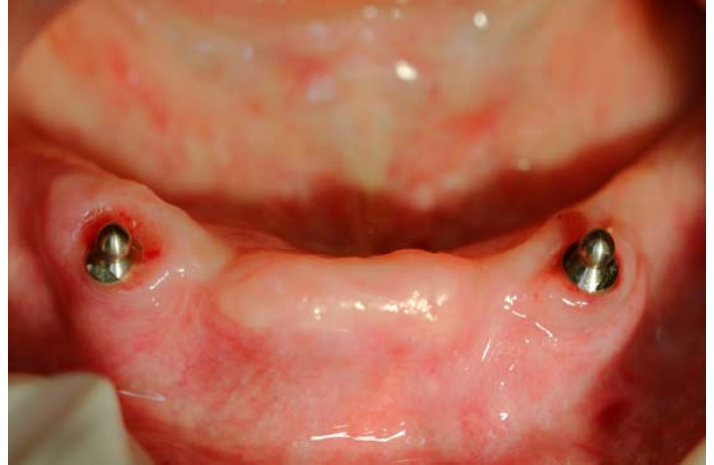

Implants on #21 & 28 with Ball attachments



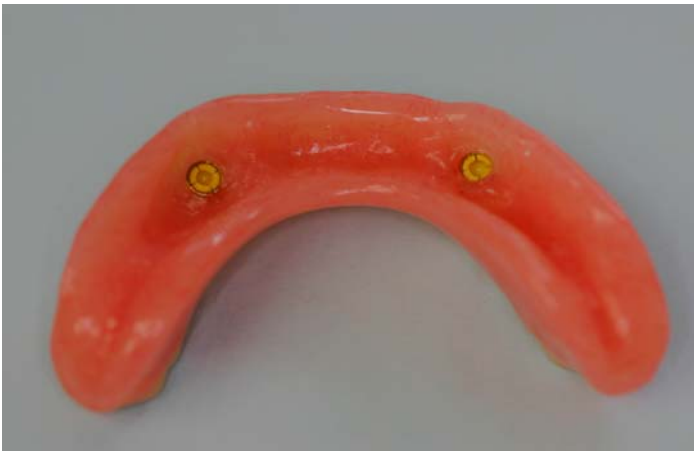

Female "Clix" attachments in lower full denture



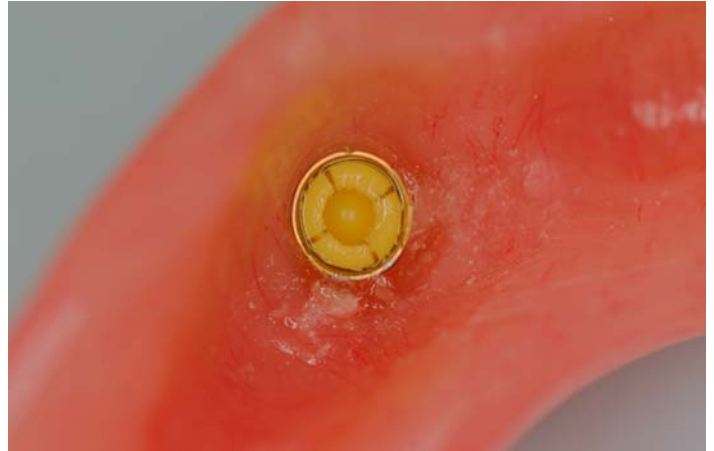

Close up of Clix attachment



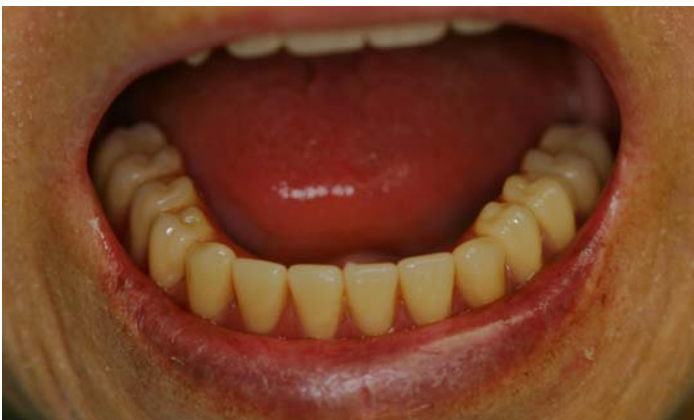

Lower Full Denture in place

