

Congenitally Missing Upper Right Lateral Incisor



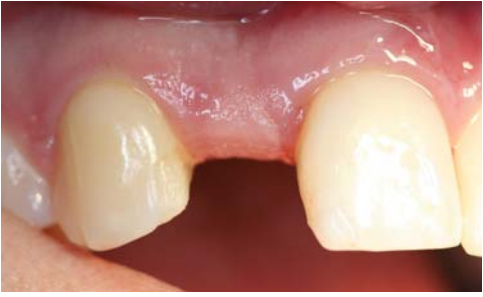

Pre-op: Congenitally missing #7



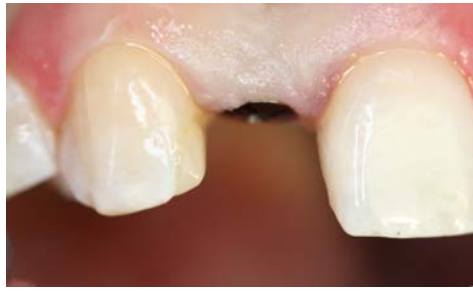

Frontal view of implant



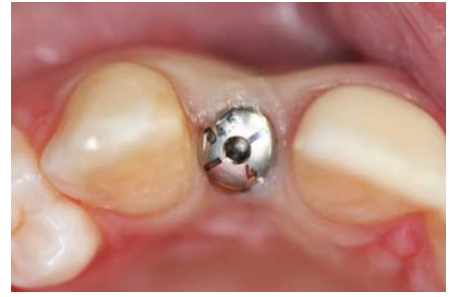

Occlusal view of implant



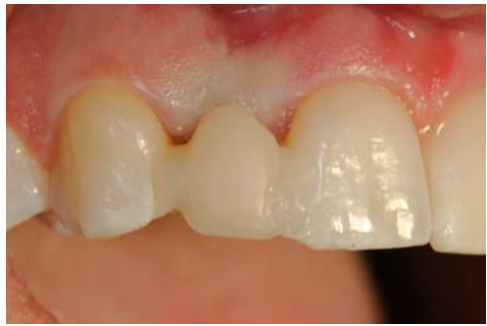

Plastic tooth bonded as provisional



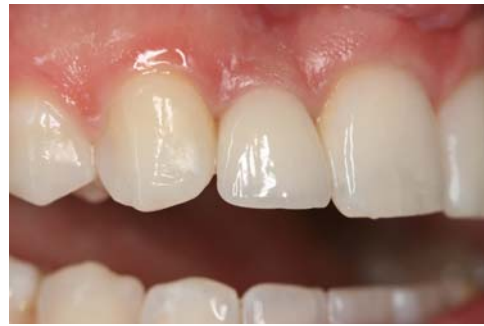

Final restoration: Screw retained PFC



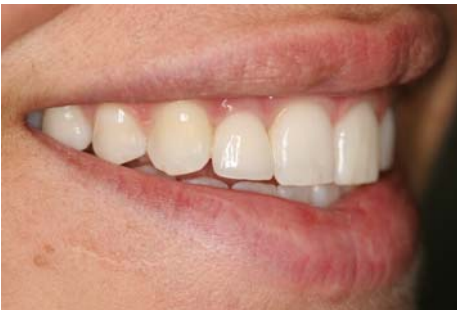

Right lateral view



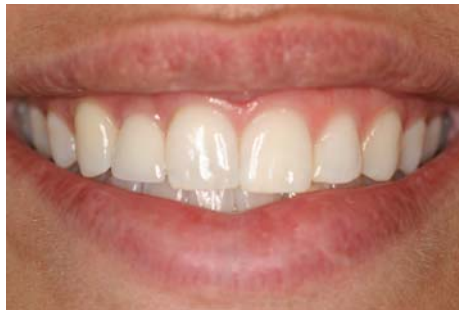

Frontal view



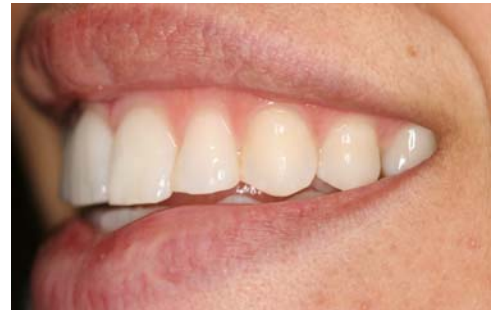

Left lateral view



Happy patient



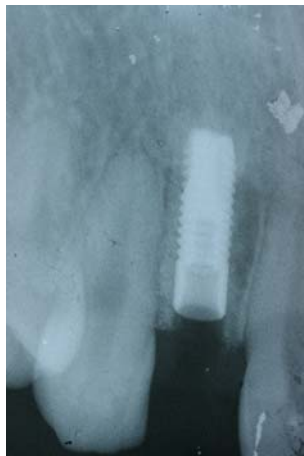

Implant



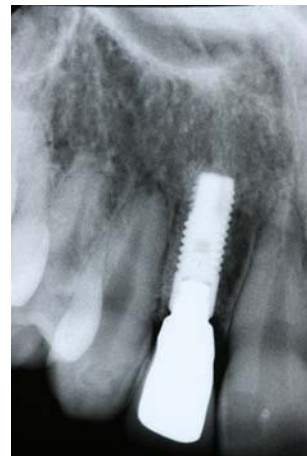

Implant-Abutment-Crown